Role of subxiphoid uniportal video-assisted thoracoscopic surgery in pulmonary metastasectomy

Hussein Elkhayat¹, Hesham M. Hamza², Mahmoud H. Elshoieby², Mohamed I. Omar², Ebrahim Aboeleuon Gaber²

¹Cardiothoracic Surgery Department, Faculty of Medicine, Assiut University, Asyut, Egypt ²Surgical Oncology Department, South Egypt Cancer Institute, Assiut University, Asyut, Egypt

Kardiochirurgia i Torakochirurgia Polska 2022; 19 (4): 232-239

Abstract

Optimal management for patients with pulmonary metastasis is still debated. True survival benefit from widely practiced pulmonary metastasectomy (PM) is yet to be proved from high-quality randomized controlled trials. The ideal surgical approach for PM is also not generally agreed. VATS offers enhanced recovery and superior functional outcomes but at the expense of less detection of lung nodules and higher possibility of narrow/positive resection margins. The subxiphoid uniportal VATS (uVATS) approach is an evolving new approach with potential advantages including simultaneous access to both lung fields, less pain and faster rehabilitation. These advantages make it a favorable approach for PM, particularly in the setting of bilateral metastases. However, its use is still limited to case reports of a small number of patients. There is room for improvements in subxiphoid uVATS due to reported technical challenges and limitations. Herein, we aim to publicize a comprehensive review of literature on applications of subxiphoid uVATS in PM.

Key words: lung metastasis, pulmonary metastasectomy, video-assisted thoracoscopic surgery (VATS), uniportal VATS, subxiphoid.

Introduction

Stage IV disease has been traditionally managed on a palliative basis with limited hopes for curative treatment. However, surgical resection is increasingly offered for selected patient cohorts with a limited metastatic disease burden with curative intent to render them disease-free [1, 2]. Pulmonary metastasectomy (PM) has been established as a therapeutic option for pulmonary metastases of extra-thoracic solid organ malignancies - which can develop in approximately 30% of patients with known primary solid cancer - in order to improve survival [3-5]. However, this claim has been challenged by a lack of solid evidencebased results from randomized controlled trials (RCTs) [6]. Perquisites for potential survival advantages from PM include isolated limited pulmonary metastases which are amenable to complete resection without major lung function compromise after proper control of the primary tumor [1]. Despite wide practice of PM over decades – almost 10% of the daily activity of thoracic surgery clinics - the standard approach for PM is still debated [7, 8].

The choice of surgical approach is determined by many factors, including:

- Lesion(s) characteristics: location, size, number, involvement of one or both lungs and associated mediastinal lymphadenopathy.
- High-quality imaging availability.
- Underlying functional reserves of the patient and performance status.

There is a shifting trend toward minimally invasive surgery, which is even rapidly evolving. Video-assisted thoracoscopic surgery (VATS) has been incorporated in various diagnostic and therapeutic aspects in the field of thoracic surgery. Shifting from conventional multi-port surgery to single-port surgery (uniportal VATS) with its modifications including subxiphoid VATS and increased application of robotic-assisted thoracic surgery (RATS) is steadily progressing in different benign and malignant disease entities.

It is worth mentioning that the topic of pulmonary metastasectomy is still debated in all its different aspects from the very basic question about the true survival benefit of surgical resection, the ideal surgical approach, either open or thoracoscopic, treatment strategy in bilateral disease, and finally which minimally invasive approach offers the best outcomes to patients. Considering the sparse con-

Address for correspondence: Mohamed I. Omar MS, MD, Surgical Oncology Department, South Egypt Cancer Institute, Assiut University, Asyut, Egypt, e-mail: mohesomar@aun.edu.eg

Received: 2.10.2022, accepted: 12.10.2022.



clusive data from RCTs, we are carrying out this review of the literature aiming to seek the best available evidence or consensus for practice, focusing on applications of subxiphoid uniportal VATS in pulmonary metastasectomy.

Level of evidence for survival advantage in pulmonary metastasectomy

Despite wide practice of PM, there is a paucity of wellpowered studies demonstrating its beneficial role in multimodality therapy of cancer patients with lung metastasis. Data are derived from retrospective and small prospective studies and registry data with absence of RCTs or satisfactory comparative analysis to provide a convincing evidence base for such wide practice (accounts for 10–20% of workload in thoracic units) [6]. This limits extrapolation of these data to all patients with pulmonary metastasis. Meticulous weighing of the potential survival benefits against the potential hazards of surgery, particularly delay of systemic therapy until recovery, is of utmost importance. The ethical question of exposing such a vulnerable cohort of patients to surgical risk without solid evidence of survival advantage remains a valid question until today.

The popularity of practicing PM was probably derived from data of an important landmark publication from the International Registry of Lung Metastasectomy (IRLM) in 1997 which reported 5206 lung metastasis patients of different disease primaries who underwent PM [4, 9]. It showed that irrespective of the primary type, complete surgical resection of all detectable metastases was associated with significant survival advantage (36% in patients with complete resection compared to 13% in patients with incomplete resection). Further advantages were observed in patients with fewer metastases and longer disease-free interval [4]. This concept has been validated and confirmed in multiple retrospective reports. However, this landmark publication, as well as these reports, has been criticized owing to the inherent flaw of selection bias. Patients in these studies are surgical candidates with favorable prognostic criteria such as limited number of metastases, long disease-free interval and good performance status. Patients with these advantageous prognostic factors are likely to survive longer irrespective of treatment offered to them. In the absence of well-matched control cases, in well-powered RCTs, it is hard to conclude that the observed survival benefit is truly due to surgical intervention and not due to favorable tumor biology in these highly selected patients. In other words, did longer survival provide opportunity for more PM operations or were PM operations the cause of longer survival?

Increased uncertainty about the value of PM was further supported by the data which can be indirectly driven from RCTs comparing intensive vs. less intensive surveillance practice after resection of primary colorectal cancer. Two large meta-analyses of RCTs showed that surveillance successfully increased the rate of detection of metastases up to 2 years earlier, which led to more surgical interventions, but there was no overall survival benefit [10, 11].

To overcome this dilemma, a call for a well-designed RCT addressing this question was made. A study protocol was made by PulMiCC trial authors to compare PM vs. no surgery in patients with lung metastasis from colorectal cancer. Based on the assumption that a 10% difference in overall mortality at 3 years is the minimally important clinical difference and the inferiority margin for the design of the PulMiCC non-inferiority trial, the authors declared that a sample size of 300 would provide 78% power to detect an increased relative risk of mortality in the non- interventional arm to 1.3. The study was stopped due to low recruitment (65 patients). The small number of trial participants prevents a conclusive answer to the research question. The estimated survival in this study was 38% (23-62%) for patients with metastasectomy and 29% (16-52%) in wellmatched controls [12]. A full report in 2020 gave survival data in all 93 randomized patients (46 PM and 47 controls). The authors concluded that there is no survival benefit for PM over non-surgical approaches because the survival of well-matched control patients is better than that previously reported in non-comparative studies. The solid belief in the advantage of PM should be revised. Large, definitive RCTs, investigating the possible benefits of the practice of PM for any tumor type, are clearly needed [13].

Role of VATS in pulmonary metastasectomy

Both VATS and open thoracotomy (OT) are widely accepted as appropriate approaches for carrying out PM [14]. On one hand, OT has demonstrated enhanced detection and hence, resection of more metastases than VATS techniques, especially for nodules deeply seated within lung parenchyma [14–16]. On the other hand, VATS has been considered a preferable approach due to superior functional outcomes, offering less pain, decreased analgesic demands, enhanced recovery, shorter hospital stay, shorter duration of chest tube drainage, decreased blood loss and transfusion requirements, decreased post-operative morbidity, less impact on pulmonary functional reserve and early recommence of systemic therapy [17].

In addition to these advantages, resection of pulmonary nodules through a minimally invasive technique induces minimal trauma to the tissues and subsequent immune response. The decreased immune response may be transferred into a delay in disease progression [18]. Moreover, at least 40% of patients with pulmonary metastases from sarcoma may experience ipsilateral or contralateral pulmonary disease relapse after surgery [19]; several studies have indicated that repeated resection is beneficial for patients with recurrent pulmonary metastases [20, 21]. Repeated thoracoscopic resections are better tolerated than OT resections regarding the pulmonary functional reserve [18]. In addition, thoracotomy is reported to carry a high rate (some studies report up to 76%) of unnecessary resections of benign nodules with the surrounding lung parenchyma [7].

The ideal access for VATS in pulmonary metastasectomy is a matter of discussion. Various techniques ranging from multiport VATS with or without utility incision, uniportal VATS, subxiphoid VATS, a hybrid approach combining VATS and an open approach to robotic-assisted technique have been reported in the literature [22, 23]. The principle of VATS is to avoid rib spreading and to perform complete resection with correct identification of the lesions.

Although no randomized controlled trials have been completed in this field, several comparative reports have examined this topic. The primary limitation for VATS PM is missing nodules as it depends on pre-operative imaging alone. The missing rate was reported in early series up to 56% of patients after attempted VATS resection [24]. However, this rate significantly dropped after improvements in CT scanning slice thickness and the expanded role of integrated PET-CT in oncology. Eckardt et al. in their prospective work sequentially operated on 89 cases with pulmonary metastasis by VATS then OT approaches [25]. The VATS team members were asked to revise imaging studies of patients then try to localize all image-detected nodules as well as any other nodules that could be found by VATS surgery. VATS surgeons were asked to record their findings but not to resect any lesions. Afterwards, the OT team implemented the surgery to resect all identifiable nodules. Their report showed that out of 140 nodules that were identified on preoperative CT, the VATS team was successful in identifying 122 (87%) nodules, while OT was able to identify all radiographically detectable nodules along with 67 additional nodules. Two-thirds of these nodules (64%) were found to be benign lesions while one-third (33%) of nodules were true metastases. The authors concluded that VATS is inadequate for the management of pulmonary metastatic disease. In a related work, Macherey et al. reported greater detection of nodules in OT compared to pre-operative imaging, though 48.5% of these lesions were found to be benign [26]. Despite the enhanced detection of additional lung nodules, resulting survival rates were reported to be comparable in thoracotomy and VATS patients [27-29]. It should be cautiously interpreted that the data are primarily derived from retrospective studies with selection bias for thoracoscopic candidates.

Lack of tactile feedback makes localization of deep nodules challenging. When lesions are difficult to localize with visual inspection or finger palpation, a number of alternative localization techniques are available, to minimize the need for conversion to thoracotomy.

These localization techniques can be categorized into four groups according to the materials used:

- localization with metallic materials: hook-wire [30–32], microcoil or spiral coil [33, 34],
- localization with dye: methylene blue [35, 36], India ink
 [37] or indigo carmine [38],
- localization with contrast agents: lipiodol [38], barium [39],
- radioguided occult lesion localization (ROLL) with radiotracers [40].

Other systems used are: image-guided VATS (iVATS) [41] and virtual-assisted lung mapping (VAL-MAP), which has evolved from bronchoscopic dye localization [42]. In spite

of their aid to optimize thoracoscopic resection, their use is surgeon/center-dependent. There is no consensus as regards the optimal method of preoperative localization [43].

The rate of pulmonary recurrence, especially ipsilaterally, which can reflect the possibility of missing small lung nodules using VATS, is still a debated issue. Data from previous studies showed that ipsilateral pulmonary recurrence for OT was in the range 14–15% compared to 12–20% for VATS. Moreover, total pulmonary recurrence for OT was 25.7–40%, as compared to 22.9-36% for VATS [44, 45]. In more than 80% of cases, recurrence is located in the nonoperated, contralateral lung or at a distant extra-thoracic site [46, 47].

In a meta-analysis of observational studies, Meng *et al.* reported eight studies which included 337 patients in the VATS group, and 485 in the OT group. Although not statistically significant, survival was in favor of the VATS group, and no difference was found in recurrence-free survival [48]. In another related article, Murakawa *et al.* reported data of 1,047 patients [49] comparing survival between VATS and OT groups. VATS metastasectomy showed a better overall survival than the open approach [49].

In a recent survey including 22 centers with expertise in VATS surgery, 88% of surgeons considered that VATS should be considered for isolated pulmonary metastasis [50]. The Society of Thoracic Surgeons proposed an expert consensus stating that a minimally invasive PM could be an effective alternative to traditional OT for selected patients due to the better postoperative recovery and enhanced quality of life outcomes [51]. However, these authors added that if a complete resection and pulmonary parenchymal sparing could not be achieved by a minimally invasive technique, open techniques should be preferred. Even without strong evidence in the literature, these recommendations reflect a change in paradigm in favor of less invasive approaches, at least for solitary lesions.

To conclude, the level of evidence supporting superiority of one approach over the other is still limited. Therefore, PM should be a trade-off between benefits to improve survival and risks of compromise to pulmonary functional reserve. A definitive approach should be tailored according to patient/disease characteristics including number, size and location of nodules, associated mediastinal nodes and underlying pulmonary functions.

Dilemma in bilateral lung oligometastases

Although the approach to bilateral lung metastasis is more debated, the basic principles remain the same; complete surgical resection is the ultimate surgical goal. Oligometastatic disease is defined as up to five nodules or nodules amenable to a therapeutic approach with curative intent [52, 53]. Median sternotomy, "clamshell" thoracotomy (i.e., a bilateral anterior thoracotomy with a transverse sternotomy), sequential bilateral thoracotomies, and simultaneous bilateral posterolateral thoracotomies have all been reported as accepted surgical approaches to the resection of bilateral pulmonary metastases [54]. No consensus has been reached on the optimal approach. In a relevant survey among members of the European Society of Thoracic Surgeons (ESTS), Internullo *et al.* asked members "Which is your preferred approach for clinical bilateral disease?" Among responders, two thirds perform bilateral staged thoracotomies. Median sternotomy (one-fourth) and bilateral sequential thoracotomies (one-fifth) came next. Bilateral VATS (staged or one stage) and clamshell thoracotomy were performed less frequently [55].

Van der Veen *et al.* advised median sternotomy as the procedure of choice for lung metastasis. Advantages are the possibility for bilateral simultaneous staging, detection of occult metastases, complete surgical clearance in one setting and decreased pain and morbidity [56]. However, advances in imaging made anticipatory exploration of both lung fields a less favorable option unless definitely indicated. In their experience of 131 patients, Regal *et al.* reported that median sternotomy reduced morbidity and allowed earlier resumption of systemic therapy [57]. None-theless, access to posterior aspects of both lungs and the lateral part of the left lower lobe may be challenging. Better angulation for stapling devices can be gained by use of lateral small incisions which are used for chest drains after surgery [58].

Bilateral thoracotomies offer excellent access to both lung fields but at the cost of postoperative pain. Some authors emphasize better access to the lymph node stations for proper staging with thoracotomies [59]. If a staged resection is assumed, then the side with the greater number of metastases is operated on first. In terms of time frame, a minimum of a 2- to 3-week interval is accepted but waiting 4 to 6 weeks is preferred. Although bimanual palpation of both lungs may reveal occult disease otherwise missed by preoperative imaging, no survival advantage was reported compared to the unilateral approach if disease is evident on one hemithorax on diagnostic imaging [60]. If further exposure is required, a transverse transection of the sternum is carried out, thereby converting to a clamshell incision [60].

Due to its minimally invasive nature, thoracoscopic resection is better tolerated and associated with superior recovery of pulmonary functions compared to open procedures. Carrying out VATS for bilateral pulmonary metastasis can, similarly, be a simultaneous or staged procedure. There are no conclusive data about superiority of one approach over the other. Classic 3-port VATS is widely performed in thoracic units for thoracoscopic management of lung metastasis. However, over the past decade, uniportal VATS (uVATS) has become a new area for enhanced development in minimally invasive thoracic surgery [61]. uVATS is viewed as a less invasive approach which allows major thoracic procedures to be performed using a single small incision through which the thoracoscope and all instruments can be applied. Reported advantages of uVATS include reduced surgical trauma, decreased degree of pain, faster recovery, providing superior cosmetic outcomes and improved patient satisfaction [62]. However, the lack of long-term data

of outcomes of uVATS, concerns about operative safety and technical challenges (limited manipulation of surgical instruments and loss of triangulation) represent some limitations to practice of uVATS. In their meta-analysis which included 8 articles, Harris *et al.* reported statistically significant reduction of the overall rate of complications, length of hospital stay and duration of postoperative drainage for patients who underwent uniportal VATS lobectomy. There were no significant differences between the two treatment groups regarding mortality, operative time, perioperative blood loss and rate of conversion to open thoracotomy [63]. It can be assuredly anticipated that with consistent reports of excellent short results, uVATS – through a small, 4 cm or less, incision – will become more and more widely accepted [64, 65].

Subxiphoid uniportal VATS surgery

Although postoperative pain and paresthesia can be reduced with uVATS due to its minimally invasive nature, they often still occur when an incision through the intercostal space is utilized. Advances in technology and innovative surgical devices have led to the development of a novel uVATS involving a subxiphoid approach which includes a 3–4 cm skin incision at the subxiphoid area, through which a thoracoscope and specialized instruments can be applied to provide access to one or both lung fields simultaneously (Figure 1) [66]. Advantages of subxiphoid uVATS include those reported for uVATS in general (reduced surgical trauma, enhanced recovery, and improved patient satisfaction) in addition to decreased degree of pain owing to avoidance of intercostal incision and superior cosmetic outcomes with no visible chest scar [66].

Hybrid transthoracic VATS and the transxiphoid handassisted approach using a subxiphoid incision was first reported by Mineo *et al.*, in 1999, for management of pulmonary metastasis [67]. Suda *et al.* reported in 2012 the use of a subxiphoid 3.5-cm incision for thymectomy in an 81-year-old woman with myasthenia gravis complicated with a thymic cyst [68]. Two years later, the author *et al.* reported a 3-cm single-incision subxiphoid approach for bilateral pulmonary metastasectomy [69]. In 2015, Wu *et al.* reported their first six consecutive thoracoscopic extended thymectomies performed through a single subxiphoid incision with no conversion to sternotomy. They concluded that the procedure is safe and feasible, with good cosmesis and promising short-term results [70].

Initially, this procedure was applied to metastasectomies, bullae disease for pneumothorax operations and anterior mediastinal tumor resections. Since then, the use of subxiphoid uVATS approaches has steadily progressed to include lobectomies. Liu *et al.* reported a subxiphoid uniportal VATS left upper lobectomy in 2014 [71]. In their single-center experience over one year duration, Yang *et al.* compared 37 patients who consecutively underwent subxiphoid uVATS lobectomies to 68 patients who underwent traditional three-port VATS. They concluded that subxiphoid uVATS lobectomy is a safe and feasible surgical pro-

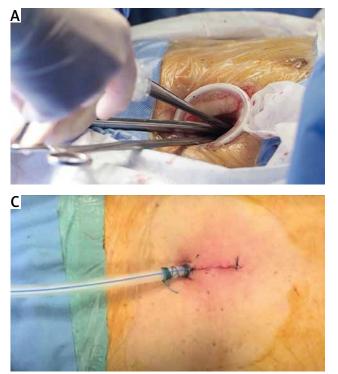

cedure, associated with reduced surgical trauma and postoperative visual analog scale (VAS) pain scores as well as improved cosmetic results compared with traditional VATS. On the other hand, operative time was longer in the subxiphoid uVATS group than in the traditional three-port VATS group. The authors reported no perioperative mortalities, and no significant differences were found in the number of retrieved lymph nodes, number of explored nodal stations, blood loss, drainage time, postoperative complications, or length of hospital stay between the two groups [72].

In another study, Song *et al.* in 2016 reported 96 cases of patients who underwent unilateral operation and 9 who underwent bilateral lung operations. Among the 9 cases undergoing synchronized bilateral resections, each case received unilateral lobectomy with contralateral pulmonary wedge resection. Right upper lobectomies represented 44.8% of all cases. All procedures were successfully performed with a complication rate of 10.5%. The average pain scores were significantly lower than those in the control group (standard intercostal uniportal VATS) (p < 0.001). The authors concluded that subxiphoid uVATS lobectomy is safe and reliable, which is appropriate for bilateral lung diseases, and significantly relieves postoperative incision pain [73].

Subxiphoid lung segmentectomies were reported by Aresu *et al.*, who described 79 consecutive patients, who underwent 84 subxiphoid segmentectomies for malignant or benign pulmonary diseases (45 segmentectomies on the right side and 39 segmentectomies on the left side). Five (6.3%) cases experienced conversion (4 to thoracotomy and 1 to conventional VATS) [74]. The same authors reported their experience in subxiphoid VATS bilateral segmentectomy for synchronous bilateral lung adenocarcinomas in a 60-year-old female patient who received right upper lobe

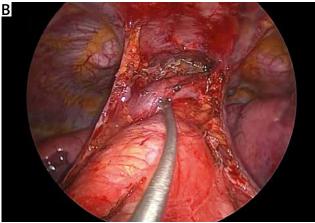

Figure 1. Operative views of subxiphoid uniportal VATS: A – Instruments' application through the same incision using a wound protector; B – operative view showing both lung fields accessed simultaneously in subxiphoid uVATS thymectomy; C – post-operative view showing intercostal tube applied from the incision

upper segmentectomy and left upper lobe apical trisegmentectomy [75].

Hernandez-Arenas *et al.* reported subxiphoid uVATS surgery for major lung resections. Of the 153 patients operated on, 105 had lobectomies and 48 had segmentectomies. Among these, 5 cases were converted to conventional VATS due to technical difficulties, and 8 cases were converted to thoracotomy due to major bleeding [76]. Ibrahim *et al.* reported a modified subxiphoid incision with addition of a small 5–10 mm separate incision at the 6–7 midaxillary line for the camera. Their study included 50 cases of different types of benign and malignant disease including anatomical resections (16 lobectomies and 9 segmentectomies) [77].

Subxiphoid uniportal VATS for pulmonary metastasectomy

Potential advantages for subxiphoid uVATS in PM are providing access to both lung fields simultaneously, avoidance of staged procedures (with inherent surgical risks attributed to any surgical procedure/anesthesia), decreasing postoperative pain scores and enhanced rehabilitation [66]. Nevertheless, the approach is limited to case reports/ series. Bilateral pulmonary metastasectomy performed by a combination of transthoracic VATS and tumor palpation through a subxiphoid incision was first reported in 1999. This approach used an 8 cm incision with transxiphoid manual palpation of both lung fields in 6 cases with pulmonary metastasis [67]. The feasibility and long-term results of this approach were further validated in 2007 [78].

In 2014, Suda *et al.* reported a case of a single 3-cm incision for bilateral wedge resection metastasectomy using the subxiphoid uVATS [69]. One year later, Liu *et al.*

reported their first two pulmonary metastasectomy cases by subxiphoid uVATS [79]. A 43-year-old female patient was admitted for resection of bilateral lung metastases for previous nasopharyngeal carcinoma. PET-CT showed five lung nodules suggestive of metastatic deposits, two nodules in the right lower lung, two in the left upper lung, and one in the left lower lung, with tumor sizes ranging from 0.7 to 1.3 cm. One of the five lesions was deep seated and required preoperative localization with the aid of methylene blue. Using a 3.5-cm subxiphoid vertical incision, with the patient placed in the supine position, all lesions were successfully resected with resection margins of the removed lesions being free from cancer. The other case was a 38-year-old female patient with breast cancer who underwent salvage right middle lobectomy for pulmonary metastasis. Kermenli T and Azar C reported a case of subxiphoid uniportal videoassisted thoracoscopic surgery for synchronous bilateral pulmonary metastasis in a 39-year-old female patient with osteosarcoma who had right lung lower lobe basal segment and left lung upper lobe posterior segment nodules and received bilateral wedge resections [80].

Proper patient selection is essential for optimal outcomes. Resectable metastatic pulmonary nodules located in the peripheral lung are excellent candidates. Deep tumors, which are not directly beneath the pleura, are difficult to localize and to confirm adequate length of surgical margins. This makes them unsuitable for subxiphoid uVATS unless preoperative marking is properly done [66].

Subxiphoid uVATS has certain challenges and limitations:

- Subxiphoid uVATS is not suitable for complex thoracic procedures, such as sleeve lobectomies, vascular reconstructions, redo surgery and surgery in a previously irradiated chest.
- 2) Control of any bleeding is difficult to achieve.
- 3) Passage of instruments to the left hemithorax may induce cardia arrhythmia and hypotension during surgery.
- Access to the posterior lung anatomy is difficult. However, it can be overcome by good lung retraction and optimizing the position of the scope.
- 5) Working on the left pleural cavity can be very challenging, especially in the case of cardiomegaly.
- 6) There remain several segments that are not amenable to resection via subxiphoid VATS, particularly S2 and S6 segmentectomies on the left and S9 and S10 bilaterally.
- 7) Proper lymph node dissection, especially station 7, is challenging. Earlier reports of subxiphoid VATS were limited to LN sampling but with increased experience the number of lymph nodes dissected gradually increased. Systematic lymph node dissection with removal of lymph nodes from at least 3 N2 stations (as per the International Association for the Study of Lung Cancer "IASLC" classification) can be done.
- 8) This approach opens the pleura bilaterally and connects the left and right thoracic cavities with each other. After surgery, if air leakage, pneumothorax or malignant pleural effusion occurs on one side, bilateral pneumothorax or effusion may result.

Conclusions

Pulmonary metastasectomy is viewed by many thoracic surgeons as a potential chance for cure that should be offered to pulmonary metastasis patients, based on data from observational studies and registry databases. However, there is a marked paucity in the literature of solid evidence from well-powered, proper-sized RCTs. The advances in the thoracic surgical field and prioritization of quality-oflife outcomes make thoracoscopic resection a more favorable approach to PM owing to enhanced recovery. There are limitations that face VATS resection and must be well addressed to achieve a broad consensus about its universal applications in PM, particularly the possibility of missing or incomplete resection of deep-seated lung nodules. uVATS, either transthoracic or subxiphoid, is increasingly applied in pulmonary resections due to the accumulating evidence of functional and cosmetic advantages over traditional VATS. Use of subxiphoid uVATS in PM is still limited to case reports of a small number of patients. There is room for improvements in subxiphoid uVATS due to reported technical challenges and limitations. Larger sample prospective studies are needed to further evaluate this emerging technique in different types of pulmonary resections, particularly PM.

Disclosure

The authors report no conflict of interest.

References

- 1. Erhunmwunsee L, Tong BC. Preoperative evaluation and indications for pulmonary metastasectomy. Thorac Surg Clin 2016; 26: 7-12.
- Petrella F, Diotti C, Rimessi A, Spaggiari L. Pulmonary metastasectomy: an overview. J Thorac Dis 2017; 9 (Suppl 12): S1291-8.
- 3. Miyazaki T, Hasegawa Y, Hanai N, Ozawa T, Hirakawa H, Suzuki A, Okamoto H, Harata I. Survival impact of pulmonary metastasectomy for patients with head and neck cancer. Head Neck 2013; 35: 1745-1751.
- Pastorino U, Buyse M, Friedel G, Ginsberg RJ, Girard P, Goldstraw P, Johnston M, McCormack P, Pass H, Putnam Jr JB, International Registry of Lung Metastases. Long-term results of lung metastasectomy: prognostic analyses based on 5206 cases. J Thorac Cardiovasc Surg 1997; 113: 37-49.
- Predina JD, Puc MM, Bergey MR, Sonnad SS, Kucharczuk JC, Staddon A, Kaiser LR, Shrager JB. Improved survival after pulmonary metastasectomy for soft tissue sarcoma. J Thorac Oncol 2011; 6: 913-919.
- Treasure T, Milošević M, Fiorentino F, Macbeth F. Pulmonary metastasectomy: what is the practice and where is the evidence for effectiveness? Thorax 2014; 69: 946-949.
- Eckardt J, Licht PB. Thoracoscopic versus open pulmonary metastasectomy: a prospective, sequentially controlled study. Chest 2012; 142: 1598-1602.
- Carballo M, Maish MS, Jaroszewski DE, Yetasook A, Bauer K, Cameron RB, Carmack Holmes E. Video-assisted thoracic surgery (VATS) for resection of metastatic adenocarcinoma as an acceptable alternative. Surg Endosc 2009; 23: 1947-1954.
- 9. Pastorino U. The development of an international registry. J Thorac Oncol 2010; 5 (6 Suppl 2): S196-7.
- Jeffery M, Hickey BE, Hider PN, See AM. Follow-up strategies for patients treated for non-metastatic colorectal cancer. Cochrane Database Syst Rev 2016; 11: Cd002200.
- Mokhles S, Macbeth F, Farewell V, Fiorentino F, Williams NR, Younes RN, Takkenberg JJM, Treasure T. Meta-analysis of colorectal cancer follow-up after potentially curative resection. Br J Surg 2016; 103: 1259-1268.
- Treasure T, Farewell V, Macbeth F, Monson K, Williams NR, Brew-Graves C, Lees B, Grigg O, Fallowfield L, PulMiCC Trial Group. Pulmonary Metastasectomy versus Continued Active Monitoring in Colorectal Cancer (PulMiCC): a multicentre randomised clinical trial. Trials 2019; 20: 718.

- Milosevic M, Edwards J, Tsang D, Dunning J, Shackcloth M, Batchelor T, Coonar A, Hasan J, Davidson B, Marchbank A, Grumett S, Williams NR, Macbeth F, Farewell V, Treasure T. Pulmonary metastasectomy in colorectal cancer: updated analysis of 93 randomized patients – control survival is much better than previously assumed. Colorectal Dis 2020; 22: 1314-1324.
- 14. Downey RJ, Bains MS. Open surgical approaches for pulmonary metastasectomy. Thorac Surg Clin 2016; 26: 13-18.
- Bini A, Grazia M, Petrella F, Chittolini M. Multiple chondromatous hamartomas of the lung. Interact Cardiovasc Thorac Surg 2002; 1: 78-80.
- Petrella F, Leo F, Dos Santos NA, Veronesi G, Solli P, Borri A, Galetta D, Gasparri R, Scanagatta P, Spaggiari L "Circular clamp" excision: a new technique for lung metastasectomy. J Thorac Cardiovasc Surg 2009; 138: 244-245.
- Numan RC, Baas P, Klomp HM, Wouters MW. Optimal surgical management of pulmonary metastases: VATS versus thoracotomy. Respirology 2016; 21: 188-190.
- Perentes JY, Krueger T, Lovis A, Ris HB, Gonzalez M. Thoracoscopic resection of pulmonary metastasis: current practice and results. Crit Rev Oncol Hematol 2015; 95: 105-113.
- Briccoli A, Rocca M, Salone M, Bacci G, Ferrari S, Balladelli A, Mercuri M. Resection of recurrent pulmonary metastases in patients with osteosarcoma. Cancer 2005; 104: 1721-1725.
- Kandioler D, Kromer E, Tuchler H, End A, Muller MR, Wolner E, Eckersberger F. Long-term results after repeated surgical removal of pulmonary metastases. Ann Thorac Surg 1998; 65: 909-912.
- Park JS, Kim HK, Choi YS, Kim K, Shim YM, Jo J, Lee WY, Chun HK, Park YS, Kang WK, Kim J. Outcomes after repeated resection for recurrent pulmonary metastases from colorectal cancer. Ann Oncol 2010; 21: 1285-1289.
- Mineo TC, Ambrogi V, Paci M, Iavicoli N, Pompeo E, Nofroni I. Transxiphoid bilateral palpation in video-assisted thoracoscopic lung metastasectomy. Arch Surg 2001; 136: 783-788.
- 23. Mineo TC, Sellitri F, Fabbi E, Ambrogi V. Uniportal non-intubated lung metastasectomy. J Visual Surg 2017; 3: 118.
- 24. McCormack PM, Bains MS, Begg CB, Burt ME, Downey RJ, Panicek DM, Rusch VW, Zakowski M, Ginsberg RJ. Role of video-assisted thoracic surgery in the treatment of pulmonary metastases: results of a prospective trial. Ann Thorac Surg 1996; 62: 213-216.
- 25. Eckardt J, Licht PB. Thoracoscopic or open surgery for pulmonary metastasectomy: an observer blinded study. Ann Thorac Surg 2014; 98: 466-469.
- Macherey S, Doerr F, Heldwein M, Hekmat K. Is manual palpation of the lung necessary in patients undergoing pulmonary metastasectomy? Interact Cardiovasc Thorac Surg 2016; 22: 351-359.
- 27. Ripley RT, Downey RJ. Pulmonary metastasectomy. J Surg Oncol 2014; 109: 42-46.
- Carballo M, Maish MS, Jaroszewski DE, Holmes CE. Video-assisted thoracic surgery (VATS) as a safe alternative for the resection of pulmonary metastases: a retrospective cohort study. J Cardiothorac Surg 2009; 4: 13.
- Mutsaerts EL, Zoetmulder FA, Meijer S, Baas P, Hart AA, Rutgers EJ. Long term survival of thoracoscopic metastasectomy vs metastasectomy by thoracotomy in patients with a solitary pulmonary lesion. Eur J Surg Oncol 2002; 28: 864-868.
- 30. Park CH, Im DJ, Lee SM, Lee JW, Hwang SH, Chong S, Cha MJ, Lee KH, Kwon W, Yong HS, Lee JW, Jin GY, Paik SH, Han K, Hur J, LOGIS investigators. LOGIS (LOcalization of Ground-glass-opacity and pulmonary lesions for mlnimal Surgery) registry: design and rationale. Contemp Clin Trials Commun 2018; 9: 60-63.
- Kastl S, Langwieler TE, Krupski-Berdien G, Demir E, Izbicki JR. Percutaneous localization of pulmonary nodules prior to thoracoscopic surgery by CT-guided hook-wire. Anticancer Res 2006; 26: 3123-3126.
- 32. Fujikawa R, Otsuki Y, Nakamura H, Funai K, Nakamura T. Marking method for peripheral non-palpable pulmonary nodules using a mobile computed tomography scanner with a navigation system. General Thorac Cardiovasc Surg 2020; 68: 1220-1223.
- 33. Rodrigues JCL, Pierre AF, Hanneman K, Cabanero M, Kavanagh J, Waddell TK, Tae-Bong C, Pakkal M, Keshavjee S, Cypel M, Yasufuku K, Nguyen ET. CTguided microcoil pulmonary nodule localization prior to video-assisted thoracoscopic surgery: diagnostic utility and recurrence-free survival. Radiology 2019; 291: 214-222.
- 34. Xu Y, Ma L, Sun H, Huang Z, Zhang Z, Xiao F, Ma Q, Li C, Zhang X, Xie S. CT-guided microcoil localization for pulmonary nodules before VATS: a retrospective evaluation of risk factors for pleural marking failure. Eur Radiol 2020; 30: 5674-5683.

- Jiang T, Lin M, Zhao M, Zhan C, Li M, Feng M, et al. Preoperative computed tomography-guided localization for pulmonary nodules with glue and dye. Thorac Cardiovasc Surgeon 2020; 68: 525-532.
- Zhang ZD, Wang HL, Liu XY, Xia FF, Fu YF. Methylene blue versus coil-based computed tomography-guided localization of lung nodules. Thorac Cardiovasc Surgeon 2020; 68: 540-544.
- Magistrelli P, D'Ambra L, Berti S, Feleppa C, Stefanini T, Falco E. Use of India ink during preoperative computed tomography localization of small peripheral undiagnosed pulmonary nodules for thoracoscopic resection. World J Surg 2009; 33: 1421-1424.
- 38. Kim KS, Beck KS, Lee KY, Moon SW. CT localization for a patient with a ground-glass opacity pulmonary nodule expecting thoracoscopy: a mixture of lipiodol and India ink. J Thorac Dis 2017; 9: E349-E353.
- Lee NK, Park CM, Kang CH, Jeon YK, Choo JY, Lee HJ, Goo JM. CT-guided percutaneous transthoracic localization of pulmonary nodules prior to videoassisted thoracoscopic surgery using barium suspension. Korean J Radiol 2012; 13: 694-701.
- Galetta D, Rampinelli C, Funicelli L, Casiraghi M, Grana C, Bellomi M, Spaggiari L. Computed tomography-guided percutaneous radiotracer localization and resection of indistinct/small pulmonary lesions. Ann Thorac Surg 2019; 108: 852-858.
- Gill RR, Barlow J, Jaklitsch MT, Schmidlin EJ, Hartigan PM, Bueno R. Imageguided video-assisted thoracoscopic resection (iVATS): translation to clinical practice-real-world experience. J Surg Oncol 2020; 121: 1225-1232.
- Sato M. Precise sublobar lung resection for small pulmonary nodules: localization and beyond. General Thorac Cardiovasc Surg 2020; 68: 684-691.
- 43. Park CH, Han K, Hur J, Lee SM, Lee JW, Hwang SH, Seo JS, Lee KH, Kwon W, Kim TH, Choi BW. Comparative effectiveness and safety of preoperative lung localization for pulmonary nodules: a systematic review and meta-analysis. Chest 2017; 151: 316-328.
- 44. Chao YK, Chang HC, Wu YC, Liu YH, Hsieh MJ, Chiang JM, Liu HP. Management of lung metastases from colorectal cancer: video-assisted thoracoscopic surgery versus thoracotomy: a case-matched study. Thorac Cardiovasc Surgeon 2012; 60: 398-404.
- Nakas A, Klimatsidas MN, Entwisle J, Martin-Ucar AE, Waller DA. Video-assisted versus open pulmonary metastasectomy: the surgeon's finger or the radiologist's eye? Eur J Cardiothorac Surg 2009; 36: 469-474.
- 46. Casiraghi M, De Pas T, Maisonneuve P, Brambilla D, Ciprandi B, Galetta D, Borri A, Gasparri R, Petrella F, Tessitore A, Guarize J, Donghi SM, Veronesi G, Solli P, Spaggiari L A 10-year single-center experience on 708 lung metastasectomies: the evidence of the "international registry of lung metastases". J Thorac Oncol 2011; 6: 1373-1378.
- 47. Younes RN, Fares AL, Gross JL Pulmonary metastasectomy: a multivariate analysis of 440 patients undergoing complete resection. Interact Cardiovasc Thorac Surg 2012; 14: 156-161.
- Meng D, Fu L, Wang L, Dai Y, Lv W, Zhang J, Hu J. Video-assisted thoracoscopic surgery versus open thoracotomy in pulmonary metastasectomy: a metaanalysis of observational studies. Interact Cardiovasc Thorac Surg 2016; 22: 200-206.
- 49. Murakawa T, Sato H, Okumura S, Nakajima J, Horio H, Ozeki Y, Asamura H, Ikeda N, Otsuka H, Matsuguma H, Yoshino I, Chida M, Nakayama M, Iizasa T, Okumura M, Shiono S, Kato R, Iida T, Matsutani N, Kawamura M, Sakao Y, Funai K, Furuyashiki G, Akiyama H, Sugiyama S, Kanauchi N, Shiraishi Y, Metastatic Lung Tumor Study Group of Japan. Thoracoscopic surgery versus open surgery for lung metastases of colorectal cancer: a multi-institutional retrospective analysis using propensity score adjustment. Eur J Cardiothorac Surg 2017; 51: 1157-1163.
- 50. Caristo JM, Tian DH, Yan TD. Pulmonary metastasectomy: a cross sectional survey. J Thorac Dis 2018; 10: 3757-3766.
- Handy JR, Bremner RM, Crocenzi TS, Detterbeck FC, Fernando HC, Fidias PM, Firestone S, Johnstone CA, Lanuti M, Litle VR, Kesler KA, Mitchell JD, Pass HI, Ross HJ, Varghese TK. Expert consensus document on pulmonary metastasectomy. Ann Thorac Surg 2019; 107: 631-649.
- 52. Hellman S, Weichselbaum RR. Oligometastases. J Clin Oncol 1995; 13: 8-10.
- 53. Treasure T. Oligometastatic cancer: an entity, a useful concept, or a therapeutic opportunity? J R Soc Med 2012; 105: 242-6.
- Ripley RT, Rusch VW. Lung metastases. In: Abeloff's Clinical Oncology (Fifth Edition). Niederhuber JE, Armitage JO, Doroshow JH, Kastan MB, Tepper JE (eds.). Churchill Livingstone, Philadelphia 2014; 764-777.
- Internullo E, Cassivi SD, Van Raemdonck D, Friedel G, Treasure T. Pulmonary metastasectomy: a survey of current practice amongst members of the European Society of Thoracic Surgeons. J Thorac Oncol 2008; 3: 1257-1266.

- van der Veen AH, van Geel AN, Hop WC, Wiggers T. Median sternotomy: the preferred incision for resection of lung metastases. Eur J Surg 1998; 164: 507-512.
- Regal AM, Reese P, Antkowiak J, Hart T, Takita H. Median sternotomy for metastatic lung lesions in 131 patients. Cancer 1985; 55: 1334-1339.
- Roth JA, Pass HI, Wesley MN, White D, Putnam JB, Seipp C. Comparison of median sternotomy and thoracotomy for resection of pulmonary metastases in patients with adult soft-tissue sarcomas. Ann Thorac Surg 1986; 42: 134-138.
- Pfannschmidt J, Klode J, Muley T, Dienemann H, Hoffmann H. Nodal involvement at the time of pulmonary metastasectomy: experiences in 245 patients. Ann Thorac Surg 2006; 81: 448-454.
- Younes RN, Gross JL, Deheinzelin D. Surgical resection of unilateral lung metastases: is bilateral thoracotomy necessary? World J Surg 2002; 26: 1112-1116.
- Reinersman JM, Passera E, Rocco G. Overview of uniportal video-assisted thoracic surgery (VATS): past and present. Ann Cardiothorac Surg 2016; 5: 112-117.
- 62. Yang X, Wang S, Qu J. Video-assisted thoracic surgery (VATS) compares favorably with thoracotomy for the treatment of lung cancer: a five-year outcome comparison. World J Surg 2009; 33: 1857-1861.
- 63. Harris CG, James RS, Tian DH, Yan TD, Doyle MP, Gonzalez-Rivas D, Cao C. Systematic review and meta-analysis of uniportal versus multiportal videoassisted thoracoscopic lobectomy for lung cancer. Ann Cardiothorac Surg 2016; 5: 76-84.
- 64. Gonzalez-Rivas D, Paradela M, Fernandez R, Delgado M, Fieira E, Mendez L, Velasco C, de la Torre Mercedes. Uniportal video-assisted thoracoscopic lobectomy: two years of experience. Ann Thorac Surg 2013; 95: 426-432.
- Wang L, Liu D, Lu J, Zhang S, Yang X. The feasibility and advantage of uniportal video-assisted thoracoscopic surgery (VATS) in pulmonary lobectomy. BMC Cancer 2017; 17: 75.
- 66. Negi T, Suda T. Subxiphoid single-port pulmonary bilateral metastasectomy. J Visual Surg 2019; 5. DOI: 10.21037/jovs.2019.05.02.
- Mineo TC, Pompeo E, Ambrogi V, Pistolese C. Video-assisted approach for transxiphoid bilateral lung metastasectomy. Ann Thorac Surg 1999; 67: 1808-1810.

- 68. Suda T, Sugimura H, Tochii D, Kihara M, Hattori Y. Single-port thymectomy through an infrasternal approach. Ann Thorac Surg 2012; 93: 334-336.
- Suda T, Ashikari S, Tochii S, Sugimura H, Hattori Y. Single-incision subxiphoid approach for bilateral metastasectomy. Ann Thorac Surg 2014; 97: 718-719.
- Wu L, Lin L, Liu M, Jiang L, Jiang G. Subxiphoid uniportal thoracoscopic extended thymectomy. J Thorac Dis 2015; 7: 1658-1660.
- Liu CC, Wang BY, Shih CS, Liu YH. Subxiphoid single-incision thoracoscopic left upper lobectomy. J Thorac Cardiovasc Surg 2014; 148: 3250-3251.
- Yang X, Wang L, Zhang C, Zhao D, Lu Y, Wang Z. The Feasibility and advantages of subxiphoid uniportal video-assisted thoracoscopic surgery in pulmonary lobectomy. World J Surg 2019; 43: 1841-1849.
- Song N, Zhao DP, Jiang L, Bao Y, Jiang GN, Zhu YM, Ding JA. Subxiphoid uniportal video-assisted thoracoscopic surgery (VATS) for lobectomy: a report of 105 cases. J Thorac Dis 2016; 8 (Suppl 3): S251-S257.
- 74. Aresu G, Weaver H, Wu L, Lin L, Jiang G, Jiang L. The Shanghai Pulmonary Hospital uniportal subxiphoid approach for lung segmentectomies. J Visual Surg 2016; 2: 172.
- 75. Aresu G, Weaver H, Wu L, Lin L, Sponga S, Jiang G, Jiang L. Uniportal subxiphoid video-assisted thoracoscopic bilateral segmentectomy for synchronous bilateral lung adenocarcinomas. J Visual Surg 2016; 2: 170.
- Hernandez-Arenas LA, Lin L, Yang Y, Liu M, Guido W, Gonzalez-Rivas D, Jiang G, Jiang L Initial experience in uniportal subxiphoid video-assisted thoracoscopic surgery for major lung resections. Eur J Cardiothorac Surg 2016; 50: 1060-1066.
- 77. Ibrahim M, Linsmeier B, Steinert M. Feasibility and advantages of a modified subxiphoidal video-assisted thoracoscopy procedure compared to established traditional video-assisted thoracoscopy procedures in intercostal access. Int J Surg Res Pract 2021; 8(127). doi.org/10.23937/2378-3397/1410127.
- Mineo TC, Ambrogi V, Mineo D, Pompeo E. Transxiphoid hand-assisted videothoracoscopic surgery. Ann Thorac Surg 2007; 83: 1978-1984.
- 79. Liu CC, Wang BY, Shih CS, Lin WC. Subxyphoid single-incision thoracoscopic pulmonary metastasectomy. Thorac Cancer 2015; 6: 230-232.
- Kermenli T, Azar C. A subxiphoid uniportal video-assisted thoracoscopic surgery for synchronous bilateral pulmonary metastasis: a case report. Turk Gogus Kalp Damar Cerrahisi Derg 2020; 28: 702-705.